

Use of a gelatin-thrombin hemostatic matrix in obstetrics and gynecological surgery

Obstetrik ve jinekolojik cerrahide jelatin-trombin hemostatik matriks kullanımı

● Selim Mısırlıoğlu¹, ● Engin Türkgeldi¹, ● Hande Yağmur¹, ● Bülent Urman², ● Barış Ata²

¹Koç University Hospital, Clinic of Obstetrics and Gynecology, İstanbul, Turkey

²Koç University Faculty of Medicine, Department of Obstetrics and Gynecology, İstanbul, Turkey

Abstract

Gelatin-thrombin matrix (GTM) is a hemostatic sealant consisting of bovine-derived gelatin matrix and human-derived thrombin, combining both mechanical and active mechanisms to achieve hemostasis. It was approved by the Food and Drug Administration in 1999. GTM has been used by several surgical specialties; however, it is a possibly an under-used tool in obstetrics and gynecology. A limited number of studies have been performed on its use during laparoscopic endometrioma excision and myomectomy. It may prove useful in endometrioma excision in reproductive aged women because it is likely to harm ovarian reserve less than electrocautery; however, this conclusion needs to be validated. The only study on GTM use in myomectomy included 50 women randomized into GTM and control groups, and showed decreased blood loss and shorter hospital stays in the GTM group. In gynecologic oncology, it was successfully used to reduce lymphocele cases in a cohort study. GTM has been used successfully in obstetrics in a handful of cases of uncontrolled bleeding from caesarean scar, placental site, ectopic pregnancy, rectovaginal hematoma, and venous plexus over the vaginal vault after emergency postpartum hysterectomy. Risk of viral transmission is a major concern about GTM, yet there are no reports on disease transmission with GTM use to date. Rare but serious adverse effects and complications have been reported such as fatal or near-fatal thromboembolism and small bowel obstruction. Although GTM is mostly a safe product, it is still not free of complications and risks. In conclusion, although routine use of GTM cannot be recommended due to concerns about its safety, cost, and availability, it may prove useful when conventional hemostatic methods such as suturing and electrocauterization fail or are not appropriate.

Keywords: Hemostatic matrix, hemostasis, gelatin-thrombin hemostatic matrix, obstetrics, gynecological surgery

Öz

Jelatin-trombin matriks (GTM), hemostaz elde etmek için hem mekanik hem de aktif mekanizmaları kullanan, sığır kaynaklı jelatin matriks ve insandan türetilmiş trombin içeren hemostatik bir yalıtkandır. 1999 yılında Gıda ve İlaç Dairesi tarafından onaylanmıştır. GTM birçok cerrahi uzmanlık alanları tarafından kullanılmıştır, ancak obstetrik ve jinekolojide muhtemelen GTM'den yeterince faydalanılmamaktadır. Laparoskopik endometrioma eksizyonu ve miyomektomi sırasında kullanımı konusunda sınırlı sayıda çalışma yapılmıştır. Üreme çağındaki kadınlarda over rezervine elektrokoterden daha az zararlı olma olasılığı nedeniyle endometrioma eksizyonunda yararlı olabilir ancak bu sonucun doğrulanması gerekir. Miyomektomide GTM kullanımı üzerine yapılan tek çalışmada, 50 kadın GTM ve kontrol grupları olarak randomize edilmiş ve GTM grubunda kan kaybının azaldığı ve hastanede kalış süresini kısaldığı gösterilmiştir. Jinekolojik onkolojide, bir kohort çalışmasında lenfosel olgularını azaltuğı görülmüştür. GTM, sezaryen skarından kaynaklanan kontrol edilemeyen kanamalar, plasental yatak kanamaları, ektopik gebelik, rektovajinal hematom ve vajinal venöz pleksuslardan kanama olan obstetrik olgularda başarılı bir şekilde kullanılmıştır. Viral bulaşma riski, GTM ile ilgili büyük bir sorun teşkil etmektedir, ancak bugüne kadar GTM kullanımı ile hastalık bulaşı konusunda herhangi bir olgu bildirilmemiştir. Ölümcül ya da morbiditesi yüksek tromboembolizm ve ince bağırsak tıkanıklığı gibi nadir fakat ciddi yan etkiler ve komplikasyonlar bildirilmiştir. GTM çoğunlukla güvenli bir ürün olmasına rağmen komplikasyon ve risklerden arınmış değildir. Sonuç olarak, GTM'nin rutin kullanımı, güvenlik, maliyet ve kullanılabilirliği ile ilgili endişelerden dolayı önerilemese de, dikiş ve elektrokoterizasyon gibi geleneksel hemostatik yöntemler başarısız olduğunda ya da uygun olmadığında yararlı olabilir.

Anahtar Kelimeler: Hemostatik matriks, hemostaz, jelatin-trombin matriks, obstetrik, jinekolojik cerrahi

Address for Correspondence/Yazışma Adresi: Selim Mısırhoğlu, MD, Koç University Hospital, Clinic of Obstetrics and Gynecology, İstanbul, Turkey Phone: +16 465 10 59 88 E-mail: misirlioglu.selim@yahoo.com ORCID ID: orcid.org/0000-0002-5390-6637 Received/Geliş Tarihi: 16.03.2018 Accepted/Kabul Tarihi: 24.06.2018

Introduction

Intraoperative hemorrhage remains a major concern of surgery in obstetrics and gynecology. Morbidity can be severe, resulting in increased transfusion rates, hospital stay, cost and rarely mortality. Although traditional methods of maintaining hemostasis (i.e., compression, suture ligation, electrocautery) usually suffice, they are not always successful or safe. In these situations, there is a need for alternative methods for achieving hemostasis. Hemostatic sealants (HS) have been developed to fulfill this need, and today a wide array of products is available. According to their mechanisms of action, they can be classified into mechanical sealants, flowable sealants, fibrin/synthetic sealants, and sealants with active ingredients⁽¹⁾. There are more than 20 commercial products on the market, and more currently in development. A commonly used combination of bovine-derived gelatin matrix and human-derived thrombin [FloSeal Hemostatic Matrix (FloSeal) Baxter Healthcare Corporation Fremont, CA 94555, USA], has both mechanical and active ingredients to achieve hemostasis^(2,3). We will use the abbreviation gelatinthrombin matrix (GTM) for, GTM in the rest of the text. GTM has been successfully used in several surgical specialties such as urology,^(4,5) neurosurgery,⁽⁶⁻⁹⁾ cardiovascular surgery,^(10,11) orthopedic surgery,^(12,13) and otorhinolaryngology;⁽¹⁴⁻¹⁷⁾ however, its use in obstetrics and gynecology is not similarly well-documented. This review aims to focus on the properties and use of GTM in obstetrics and gynecology.

Properties and mechanism of action

The gelatin matrix is created by gelatinization of collagen extracted from bovine corium. The collagen fibers are crosslinked and stabilized with glutaraldehyde, and the thrombin is extracted from pooled human plasma. These two components are packaged separately, stored at room temperature, and mixed just prior to use^(2,18). GTM has two mechanisms of action (Figure 1 and Figure 2). First, the gelatin matrix fills the bleeding site with gelatin granules and swells, generating a stable clot. The gel conforms to the contour of the wound, through asymmetrical or irregular surfaces, providing a tamponade effect. A spontaneously forming clot also triggers contact activation of platelets, contributing further to hemostasis. Next, the extrinsic thrombin component of GTM converts fibrinogen into a fibrin polymer, which promotes fibrin formation at the end of the coagulation cascade. Over the course of 6-8 weeks, the GTM granules are absorbed without any residue^(18,19).

It is important to note that GTM functions only in the presence of fibrinogen in the clot. Therefore, it is effective



Figure 2. Gelatin-thrombin hemostatic matrixTM mechanism of action (Courtesy of Oz et al.⁽¹⁹⁾ used with permission)

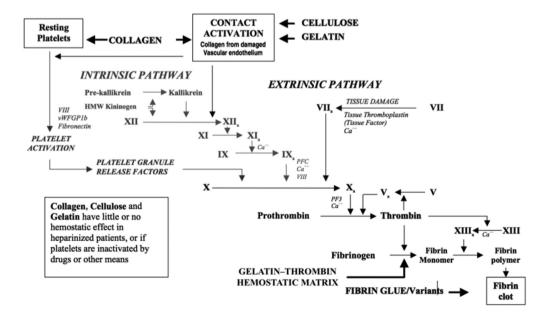

Figure 1. Coagulation cascade and hemostatic technologies (Courtesy of Oz et al.⁽¹⁸⁾ used with permission)

in active bleeding sites exclusively. Excess product should be removed to avoid swelling. Nevertheless, care should be taken because aggressive irrigation, suction or any action that could disrupt or remove the clot itself because it would nullify the effect of GTM^(2,18,19). Finally, its application or injection into blood vessels should be strictly avoided because GTM intravasation may result in thromboembolism, as discussed in the "safety and adverse effects of GTM in gynecological surgery" section⁽²⁰⁾. GTM was approved by the United States Food and Drug Administration (FDA) in 1999⁽²¹⁾.

Gelatin-thrombin matrix in gynecology and obstetrics

GTM is a possibly an under-used tool in obstetrics and gynecology, as reflected in the paucity of literature regarding the related use of this substance. Studies are only available for a handful of indications, and a substantial number of publications are case reports.

Ovarian cystectomy

Most of the studies on GTM in gynecologic surgery are in the context of ovarian cystectomies. Unlike the other investigations on GTM, their primary outcomes are the prevention of blood loss and the preservation of the ovarian reserve. Angioli et al.⁽²²⁾ were the first to investigate the effectiveness of GTM during laparoscopic endometrioma excision. In their pilot study, they used GTM for hemostasis in the first 8 patients and bipolar forceps or carbondioxide laser in the following 12 patients with symptomatic endometriomas measuring ≥3 cm. Hemostasis was achieved in all patients within 3 minutes with a median time of 172 and 182 seconds in the control and GTM groups, respectively (p=0.19). Although the average blood loss was less in the GTM group, the difference was short of being statistically significant (p=0.37). Growing evidence shows a detrimental effect of endometrioma excision on ovarian reserve⁽²³⁻²⁸⁾. Alternative methods are being investigated because a possible factor is the use of electrocautery for hemostasis⁽²⁹⁾. After being proven effective in endometriomas by Angioli et al.⁽²²⁾ GTM was compared with electrocautery in three randomized controlled trials (RCT). Sönmezer et al.⁽³⁰⁾ recruited 30 women with a unilateral endometriomas ≥4 cm. Despite being allocated to GTM, two patients required bipolar cautery for hemostasis and were excluded from the analysis of ovarian reserve. Preoperative and postoperative hemoglobin levels were comparable between the groups. Anti-müllerian hormone (AMH) levels were measured preoperatively, and at the first and third post-operative months. One month after surgery, the decrease in AMH was significantly higher in the bipolar cautery than the GTM group (56% vs. 29%, respectively, p=0.001); however, it was not significantly different at the third month (23% vs. 19%, respectively, p=0.467). In another RCT including 100 patients, Song et al.⁽³¹⁾ compared AMH levels between GTM and electrocautery at the third post-operative month following laparoscopic

excision of endometriomas. Three patients in the GTM group required bipolar coagulation and two patients in the bipolar cautery group needed ovarian suturing for hemostasis. Estimated blood loss was similar in both groups (67.3± 49.9 mL in the bipolar cautery group vs. 55.9±45.4 mL in the GTM group, p=0.22). However, the percentage decline in AMH levels was significantly higher in the bipolar cautery group than in the GTM group (16.1% vs. 41.2%, respectively; p=0.004). The third RCT included 60 women with bilateral endometriomas⁽³²⁾. Either GTM or bipolar coagulation was used for hemostasis, and serum AMH levels were compared between the groups at the third post-operative month. Women in the GTM group had a significantly higher mean AMH level than the bipolar cautery group (1.68±0.32 ng/ dL vs. 1.08 ±0.32 ng/mL). It should be noted that this trial remained as an abstract and did not develop into a full-text article; therefore, detailed information about the methods and results are not available. In our systematic review and metaanalysis of the effect of hemostatic methods on ovarian reserve following laparoscopic endometrioma excision, we found that although bipolar cautery caused a significantly greater decline in AMH compared with alternative methods, namely GTM and suturing [95% confidence interval (CI)=-13.00, -0.90], the difference was not significant in the subgroup analysis comparing bipolar coagulation and GTM (95% CI=-14.07, 2.53)⁽²⁹⁾. We concluded that although the latter was possibly a false-negative finding due to a small sample size and there was moderate quality evidence supporting its use, we were still hesitant to suggest the widespread application of GTM due to its marginal benefit, additional cost, and possible adverse effects. To the best of our knowledge, there are no published studies about the use of GTM during the excision of other types of ovarian cysts, except for a case report by Ebert et al.⁽³³⁾ about stripping an ovarian serous cystadenoma.

Myomectomy

Even though myomectomy is a commonly performed procedure that can cause significant blood loss, there is limited data on the use of GTM in myomectomy. Raga et al.⁽³⁴⁾ randomized 50 women with symptomatic fibroids larger than the size of a 16 weeks' pregnant uterus who were undergoing conventional myomectomy into GTM and control groups. GTM or sterile saline was applied to the fibroid bed immediately after the removal of the fibroid and before uterine wound closure. Blood loss was estimated as the sum of the weight change in the gauzes and the blood volume in the suction bottle. The average intraoperative blood loss was 80±25.5 mL (range, 25-150 mL) and 625±120.5 mL (range, 250-950 mL) for the GTM and control groups, respectively (p<0.005). Likewise, average postoperative blood loss, measured by surgical drains, was significantly more in the control group (25±5 mL vs. 250±75 mL, p<0.005). Although none of the women in the GTM group required blood

transfusion, 5 patients were transfused in the control group. All of this translated into longer hospital stays for the control group (p<0.005). The small sample size and possible lack of blinding are drawbacks of this study and it is unfortunate that no other trial has been performed to support or oppose its findings.

Gynecologic oncology

It is interesting that the use of GTM has not been reported much in gynecologic oncological surgery, a field where hemostasis is of utmost importance and bleeding from or around many vital organs or tissues is expected. Yet, its use in pelvic lymph drainage and wound healing has drawn some attention.

Han et al.⁽³⁵⁾ reported the case of an 86-year-old woman who had undergone wide radical excision and bilateral inguinal lymphadenectomy for vulvar cancer. She had bilateral inguinal wound separation and excessive lymphorrhea postoperatively. Application of GTM resulted in successful granulation formation. Perfect wound healing and no drainage from the groin was reported two months later.⁽³⁵⁾

In addition to this case-report, there is only one cohort article that studied the effect of GTM for the treatment pelvic lymphoceles. In this study, 50 patients underwent pelvic +/- paraaortic lymphadenectomy for various gynecologic cancers. In the study group, 5 mL GTM and its spray form (Coseal[®]) was used at the lymphadenectomy side instead of a pelvic drainage system. Pelvic drainage systems were used in the control group. Application of GTM decreased the hospital stay and the number of symptomatic lymphoceles in patients with gynecologic malignancies⁽³⁶⁾.

Ectopic pregnancy

Another scenario where a gynecologic surgeon can encounter uncontrolled bleeding is ectopic pregnancy. Although most tubal pregnancies are managed successfully with salpingectomy or salpingostomy, additional measures may be required to control bleeding. Clapp and Huang⁽³⁷⁾ reported two cases of tubal ectopic pregnancies where electrocautery failed to achieve hemostasis and GTM was used successfully. Interestingly, Watrowski(38) reported two cases of tubal pregnancies managed through salpingostomy where they used only GTM for hemostasis. Due to its cost, limited availability, and yet-to-be-proven efficacy, this approach is far from being the standard. It remains a viable option in patients who wish to preserve their fallopian tubes. Gorry et al.⁽³⁹⁾ and Watrowski et al.⁽⁴⁰⁾ reported cases of primary peritoneal pregnancy and primary omental pregnancy where GTM was used successfully to control bleeding.

Obstetrics

The literature on the use of GTM in obstetrics is limited to a few cases in the context of postpartum hemorrhage. Moatti et al.⁽⁴¹⁾ described a case of massive post-partum hemorrhage

forming a rectovaginal hematoma that could not be controlled with conventional methods; application of GTM with packing provided hemostasis. Another case, uncontrolled bleeding from the venous plexus along the vaginal vault after emergency postpartum hysterectomy in a patient with disseminated intravascular coagulopathy was managed successfully with GTM⁽⁴²⁾. A patient with acute fatty liver of pregnancy who presented with acute hepatic and renal failure along with a hypofibrinogenemia was noted to have bleeding after vaginal delivery by vacuum extraction. This was controlled with intrauterine, vaginal application of GTM and recombinant activated human factor VIIa transfusion(43). Finally, GTM proved successful in a woman with post-partum hemorrhage due to vaginal laceration that could not be controlled using traditional techniques due to "poor tissue quality"⁽⁴⁴⁾. Similar cases of bleeding from a caesarean scar⁽⁴⁵⁾ and placental site^(46,47) were controlled with GTM. These reports show that GTM can be an option in post-partum hemorrhage in cases where traditional methods fail.

Safety and adverse effects of gelatin-thrombin matrix in gynecologic surgery

As with any other product that contains human or animal derived components, GTM poses a theoretical risk of viral transmission. Although this risk can be reduced by screening donors and tracing cattle, it cannot be ruled out with current technology⁽⁶⁾. There are no reports of disease transmission from the currently available GTM products in the literature. Thromboembolism is another major concern about GTM and HS in general. Fatal pulmonary thromboembolism has been reported following the use of GTM during spinal surgery in a 78-year-old woman⁽²⁰⁾. She developed dyspnea with right-sided heart failure due to left pulmonary artery embolization 8 hours after surgery. Autopsy revealed that the thrombus in the pulmonary artery contained acellular eosinophilic granules with enclosed fibrin and thrombocytes, convincing the pathologists that thromboembolism was a result of embolization of GTM granules from the application site to the pulmonary artery. The authors suggested that continuous uptake of small amounts of GTM through small vessels around the paravertebral site was the cause of thromboembolism. The injury to the vessel wall might have triggered the coagulation cascade that caused the migration of GTM granules. Therefore, surgeons should be careful about the risk of intravascular thrombus formation when GTM is used around relatively large-sized vessels.

Another case report involving an 18-year-old woman who developed peri-operative disseminated intravascular coagulation and acute right-sided heart failure that occurred during spinal surgery immediately after the application of an absorbable gelatin powder mixed with bovine thrombin. This event was attributed to unintentional intravasation of HS⁽⁴⁸⁾. Small bowel obstruction (SBO) is another potential serious complication after application of GTM or similar HS in the

Introduction

Intraoperative hemorrhage remains a major concern of surgery in obstetrics and gynecology. Morbidity can be severe, resulting in increased transfusion rates, hospital stay, cost and rarely mortality. Although traditional methods of maintaining hemostasis (i.e., compression, suture ligation, electrocautery) usually suffice, they are not always successful or safe. In these situations, there is a need for alternative methods for achieving hemostasis. Hemostatic sealants (HS) have been developed to fulfill this need, and today a wide array of products is available. According to their mechanisms of action, they can be classified into mechanical sealants, flowable sealants, fibrin/synthetic sealants, and sealants with active ingredients⁽¹⁾. There are more than 20 commercial products on the market, and more currently in development. A commonly used combination of bovine-derived gelatin matrix and human-derived thrombin [FloSeal Hemostatic Matrix (FloSeal) Baxter Healthcare Corporation Fremont, CA 94555, USA], has both mechanical and active ingredients to achieve hemostasis^(2,3). We will use the abbreviation gelatinthrombin matrix (GTM) for, GTM in the rest of the text. GTM has been successfully used in several surgical specialties such as urology,^(4,5) neurosurgery,⁽⁶⁻⁹⁾ cardiovascular surgery,^(10,11) orthopedic surgery,^(12,13) and otorhinolaryngology;⁽¹⁴⁻¹⁷⁾ however, its use in obstetrics and gynecology is not similarly well-documented. This review aims to focus on the properties and use of GTM in obstetrics and gynecology.

Properties and mechanism of action

The gelatin matrix is created by gelatinization of collagen extracted from bovine corium. The collagen fibers are crosslinked and stabilized with glutaraldehyde, and the thrombin is extracted from pooled human plasma. These two components are packaged separately, stored at room temperature, and mixed just prior to use^(2,18). GTM has two mechanisms of action (Figure 1 and Figure 2). First, the gelatin matrix fills the bleeding site with gelatin granules and swells, generating a stable clot. The gel conforms to the contour of the wound, through asymmetrical or irregular surfaces, providing a tamponade effect. A spontaneously forming clot also triggers contact activation of platelets, contributing further to hemostasis. Next, the extrinsic thrombin component of GTM converts fibrinogen into a fibrin polymer, which promotes fibrin formation at the end of the coagulation cascade. Over the course of 6-8 weeks, the GTM granules are absorbed without any residue^(18,19).

It is important to note that GTM functions only in the presence of fibrinogen in the clot. Therefore, it is effective



Figure 2. Gelatin-thrombin hemostatic matrixTM mechanism of action (Courtesy of Oz et al.⁽¹⁹⁾ used with permission)



Figure 1. Coagulation cascade and hemostatic technologies (Courtesy of Oz et al.⁽¹⁸⁾ used with permission)

in active bleeding sites exclusively. Excess product should be removed to avoid swelling. Nevertheless, care should be taken because aggressive irrigation, suction or any action that could disrupt or remove the clot itself because it would nullify the effect of GTM^(2,18,19). Finally, its application or injection into blood vessels should be strictly avoided because GTM intravasation may result in thromboembolism, as discussed in the "safety and adverse effects of GTM in gynecological surgery" section⁽²⁰⁾. GTM was approved by the United States Food and Drug Administration (FDA) in 1999⁽²¹⁾.

Gelatin-thrombin matrix in gynecology and obstetrics

GTM is a possibly an under-used tool in obstetrics and gynecology, as reflected in the paucity of literature regarding the related use of this substance. Studies are only available for a handful of indications, and a substantial number of publications are case reports.

Ovarian cystectomy

Most of the studies on GTM in gynecologic surgery are in the context of ovarian cystectomies. Unlike the other investigations on GTM, their primary outcomes are the prevention of blood loss and the preservation of the ovarian reserve. Angioli et al.⁽²²⁾ were the first to investigate the effectiveness of GTM during laparoscopic endometrioma excision. In their pilot study, they used GTM for hemostasis in the first 8 patients and bipolar forceps or carbondioxide laser in the following 12 patients with symptomatic endometriomas measuring ≥3 cm. Hemostasis was achieved in all patients within 3 minutes with a median time of 172 and 182 seconds in the control and GTM groups, respectively (p=0.19). Although the average blood loss was less in the GTM group, the difference was short of being statistically significant (p=0.37). Growing evidence shows a detrimental effect of endometrioma excision on ovarian reserve⁽²³⁻²⁸⁾. Alternative methods are being investigated because a possible factor is the use of electrocautery for hemostasis⁽²⁹⁾. After being proven effective in endometriomas by Angioli et al.⁽²²⁾ GTM was compared with electrocautery in three randomized controlled trials (RCT). Sönmezer et al.⁽³⁰⁾ recruited 30 women with a unilateral endometriomas ≥4 cm. Despite being allocated to GTM, two patients required bipolar cautery for hemostasis and were excluded from the analysis of ovarian reserve. Preoperative and postoperative hemoglobin levels were comparable between the groups. Anti-müllerian hormone (AMH) levels were measured preoperatively, and at the first and third post-operative months. One month after surgery, the decrease in AMH was significantly higher in the bipolar cautery than the GTM group (56% vs. 29%, respectively, p=0.001); however, it was not significantly different at the third month (23% vs. 19%, respectively, p=0.467). In another RCT including 100 patients, Song et al.⁽³¹⁾ compared AMH levels between GTM and electrocautery at the third post-operative month following laparoscopic

excision of endometriomas. Three patients in the GTM group required bipolar coagulation and two patients in the bipolar cautery group needed ovarian suturing for hemostasis. Estimated blood loss was similar in both groups (67.3± 49.9 mL in the bipolar cautery group vs. 55.9±45.4 mL in the GTM group, p=0.22). However, the percentage decline in AMH levels was significantly higher in the bipolar cautery group than in the GTM group (16.1% vs. 41.2%, respectively; p=0.004). The third RCT included 60 women with bilateral endometriomas⁽³²⁾. Either GTM or bipolar coagulation was used for hemostasis, and serum AMH levels were compared between the groups at the third post-operative month. Women in the GTM group had a significantly higher mean AMH level than the bipolar cautery group (1.68±0.32 ng/ dL vs. 1.08 ±0.32 ng/mL). It should be noted that this trial remained as an abstract and did not develop into a full-text article; therefore, detailed information about the methods and results are not available. In our systematic review and metaanalysis of the effect of hemostatic methods on ovarian reserve following laparoscopic endometrioma excision, we found that although bipolar cautery caused a significantly greater decline in AMH compared with alternative methods, namely GTM and suturing [95% confidence interval (CI)=-13.00, -0.90], the difference was not significant in the subgroup analysis comparing bipolar coagulation and GTM (95% CI=-14.07, 2.53)⁽²⁹⁾. We concluded that although the latter was possibly a false-negative finding due to a small sample size and there was moderate quality evidence supporting its use, we were still hesitant to suggest the widespread application of GTM due to its marginal benefit, additional cost, and possible adverse effects. To the best of our knowledge, there are no published studies about the use of GTM during the excision of other types of ovarian cysts, except for a case report by Ebert et al.⁽³³⁾ about stripping an ovarian serous cystadenoma.

Myomectomy

Even though myomectomy is a commonly performed procedure that can cause significant blood loss, there is limited data on the use of GTM in myomectomy. Raga et al.⁽³⁴⁾ randomized 50 women with symptomatic fibroids larger than the size of a 16 weeks' pregnant uterus who were undergoing conventional myomectomy into GTM and control groups. GTM or sterile saline was applied to the fibroid bed immediately after the removal of the fibroid and before uterine wound closure. Blood loss was estimated as the sum of the weight change in the gauzes and the blood volume in the suction bottle. The average intraoperative blood loss was 80±25.5 mL (range, 25-150 mL) and 625±120.5 mL (range, 250-950 mL) for the GTM and control groups, respectively (p<0.005). Likewise, average postoperative blood loss, measured by surgical drains, was significantly more in the control group (25±5 mL vs. 250±75 mL, p<0.005). Although none of the women in the GTM group required blood

transfusion, 5 patients were transfused in the control group. All of this translated into longer hospital stays for the control group (p<0.005). The small sample size and possible lack of blinding are drawbacks of this study and it is unfortunate that no other trial has been performed to support or oppose its findings.

Gynecologic oncology

It is interesting that the use of GTM has not been reported much in gynecologic oncological surgery, a field where hemostasis is of utmost importance and bleeding from or around many vital organs or tissues is expected. Yet, its use in pelvic lymph drainage and wound healing has drawn some attention.

Han et al.⁽³⁵⁾ reported the case of an 86-year-old woman who had undergone wide radical excision and bilateral inguinal lymphadenectomy for vulvar cancer. She had bilateral inguinal wound separation and excessive lymphorrhea postoperatively. Application of GTM resulted in successful granulation formation. Perfect wound healing and no drainage from the groin was reported two months later.⁽³⁵⁾

In addition to this case-report, there is only one cohort article that studied the effect of GTM for the treatment pelvic lymphoceles. In this study, 50 patients underwent pelvic +/- paraaortic lymphadenectomy for various gynecologic cancers. In the study group, 5 mL GTM and its spray form (Coseal[®]) was used at the lymphadenectomy side instead of a pelvic drainage system. Pelvic drainage systems were used in the control group. Application of GTM decreased the hospital stay and the number of symptomatic lymphoceles in patients with gynecologic malignancies⁽³⁶⁾.

Ectopic pregnancy

Another scenario where a gynecologic surgeon can encounter uncontrolled bleeding is ectopic pregnancy. Although most tubal pregnancies are managed successfully with salpingectomy or salpingostomy, additional measures may be required to control bleeding. Clapp and Huang⁽³⁷⁾ reported two cases of tubal ectopic pregnancies where electrocautery failed to achieve hemostasis and GTM was used successfully. Interestingly, Watrowski(38) reported two cases of tubal pregnancies managed through salpingostomy where they used only GTM for hemostasis. Due to its cost, limited availability, and yet-to-be-proven efficacy, this approach is far from being the standard. It remains a viable option in patients who wish to preserve their fallopian tubes. Gorry et al.⁽³⁹⁾ and Watrowski et al.⁽⁴⁰⁾ reported cases of primary peritoneal pregnancy and primary omental pregnancy where GTM was used successfully to control bleeding.

Obstetrics

The literature on the use of GTM in obstetrics is limited to a few cases in the context of postpartum hemorrhage. Moatti et al.⁽⁴¹⁾ described a case of massive post-partum hemorrhage

forming a rectovaginal hematoma that could not be controlled with conventional methods; application of GTM with packing provided hemostasis. Another case, uncontrolled bleeding from the venous plexus along the vaginal vault after emergency postpartum hysterectomy in a patient with disseminated intravascular coagulopathy was managed successfully with GTM⁽⁴²⁾. A patient with acute fatty liver of pregnancy who presented with acute hepatic and renal failure along with a hypofibrinogenemia was noted to have bleeding after vaginal delivery by vacuum extraction. This was controlled with intrauterine, vaginal application of GTM and recombinant activated human factor VIIa transfusion(43). Finally, GTM proved successful in a woman with post-partum hemorrhage due to vaginal laceration that could not be controlled using traditional techniques due to "poor tissue quality"⁽⁴⁴⁾. Similar cases of bleeding from a caesarean scar⁽⁴⁵⁾ and placental site^(46,47) were controlled with GTM. These reports show that GTM can be an option in post-partum hemorrhage in cases where traditional methods fail.

Safety and adverse effects of gelatin-thrombin matrix in gynecologic surgery

As with any other product that contains human or animal derived components, GTM poses a theoretical risk of viral transmission. Although this risk can be reduced by screening donors and tracing cattle, it cannot be ruled out with current technology⁽⁶⁾. There are no reports of disease transmission from the currently available GTM products in the literature. Thromboembolism is another major concern about GTM and HS in general. Fatal pulmonary thromboembolism has been reported following the use of GTM during spinal surgery in a 78-year-old woman⁽²⁰⁾. She developed dyspnea with right-sided heart failure due to left pulmonary artery embolization 8 hours after surgery. Autopsy revealed that the thrombus in the pulmonary artery contained acellular eosinophilic granules with enclosed fibrin and thrombocytes, convincing the pathologists that thromboembolism was a result of embolization of GTM granules from the application site to the pulmonary artery. The authors suggested that continuous uptake of small amounts of GTM through small vessels around the paravertebral site was the cause of thromboembolism. The injury to the vessel wall might have triggered the coagulation cascade that caused the migration of GTM granules. Therefore, surgeons should be careful about the risk of intravascular thrombus formation when GTM is used around relatively large-sized vessels.

Another case report involving an 18-year-old woman who developed peri-operative disseminated intravascular coagulation and acute right-sided heart failure that occurred during spinal surgery immediately after the application of an absorbable gelatin powder mixed with bovine thrombin. This event was attributed to unintentional intravasation of HS⁽⁴⁸⁾. Small bowel obstruction (SBO) is another potential serious complication after application of GTM or similar HS in the peritoneal cavity⁽⁴⁹⁻⁵²⁾. SBO following its use in gynecological surgery was first reported in 2009⁽⁵¹⁾. GTM was applied after iatrogenic injury to the inferior vena cava during laparoscopic lymphadenectomy for endometrial cancer. The patient developed nausea, vomiting, and abdominal pain on the 6th postoperative day and bowel sounds were absent. She was initially managed conservatively, but diagnostic laparoscopy was required on the 11th postoperative day. Adhesions were seen on the GTM application site only and this was thought to be the obvious cause of obstruction. A 15-cm small bowel segment was resected. Pathologic evaluation showed significant fibrotic changes caused by a foreign material, in accordance with a GTM product. Suzuki et al.⁽⁵²⁾ reported two cases of laparoscopic gynecologic procedures complicated by SBO, possibly related to the use of a hemostatic agent. In the first case, a 44-year-old woman who underwent laparoscopic myomectomy, a single dose of GTM (4 mL in total) was administered to the hysterotomy site for persistent oozing. She was re-admitted with severe pelvic pain on 4th postoperative day. In the second case, total laparoscopic hysterectomy and bilateral adnexectomy was performed and GTM was applied to control the bleeding from the left pelvic side wall after adhesiolysis. In both cases, SBO was noted at the GTM application sites during diagnostic laparoscopy (Figure 3). The authors concluded that triggering of an allergic reaction and formation of eosinophilic granulomatous tissue may result in intraperitoneal adhesions and SBO⁽⁵²⁾. In the light of these case reports, it is suggested to wait for two minutes after GTM application and remove the excess material with gentle irrigation to decrease the risk for developing granulomatous tissue, which could result in SBO. These reports show that although GTM is mostly a safe product, it is still not free of risk. These are important considerations before its use because safer alternatives such as suturing or compression

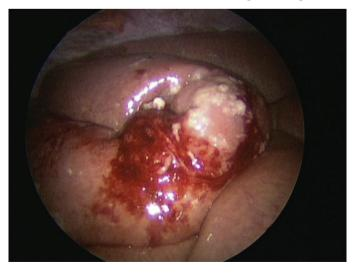

Figure 3. Granulation tissue and significant inflammatory reaction seen at the site of bowel adhesions (Courtesy of Suzuki et al.⁽⁵²⁾ used with permission)

are available. GTM is a hemostat consisting of bovine-derived gelatin matrix and human-derived thrombin, combining both mechanical and active ingredient mechanisms to achieve hemostasis. Although it cannot be recommended as the first-line method due to concerns about safety, cost, and availability, it may be useful when conventional hemostatic methods such as suturing and electrocautery fail or are not appropriate. Moreover, it may prove useful in endometrioma excision in reproductive aged women because it is likely to harm ovarian reserve less than electrocautery. However, this should be validated with high quality studies. AThis research did not receive any specific grant from funding agencies in the public, commercial, or not-for-profit sectors.

Acknowledgments

We thank Jay R. Patibandla, MD as native speaker who has been working in NYU Langone Perlmutter Cancer Center for his contribution to correct the language.

Ethics

Peer-review: Externally peer-reviewed.

Authorship Contributions

Surgical and Medical Practices: S.M., E.T., Concept: B.U., B.A., Design: B.U., B.A., Data Collection or Processing: S.M., E.T., Analysis or Interpretation: S.M., E.T., B.A., Literature Search: H.Y., Writing: S.M., E.T., B.A.,

Conflict of Interest: No conflict of interest was declared by the authors.

Financial Disclosure: The authors declared that this study received no financial support.

References

- Forcillo J, Perrault LP. Armentarium of topical hemostatic products in cardiovascular surgery: an update. Transfus Apher Sci 2014;50:26-31.
- Schreiber MA, Neveleff DJ. Achieving hemostasis with topical hemostats: making clinically and economically appropriate decisions in the surgical and trauma settings. AORN J 2011;94:1-20.
- Lee DI, Uribe C, Eichel L, Khonsari S, Basillote J, Park HK, et al. Sealing percutaneous nephrolithotomy tracts with gelatin matrix hemostatic sealant: initial clinical use. J Urol 2004;171:575-8.
- Li CC, Yeh HC, Lee HY, Li WM, Ke HL, Hsu AH, et al. Laparoscopic partial nephrectomy without intracorporeal suturing. Surg Endosc 2016;30:1585-91.
- Park BR, Kuehl DR. Hemostatic Matrix (FloSeal) as Treatment for Urethral Crush Injury After Failure of Traditional Hemostatic Technique. Ann Emerg Med 2016;68:751-3.
- Yao HH, Hong MK, Drummond KJ. Haemostasis in neurosurgery: what is the evidence for gelatin-thrombin matrix sealant? J Clin Neurosci 2013;20:349-56.
- Reeves A, Muhonen M, Loudon W. FloSeal hemostatic matrix use for intraventricular hemorrhage during a neuroendoscopic procedure. Minim Invasive Neurosurg 2011;54:132-4.
- Landi A, Gregori F, Marotta N, Delfini R. Efficacy, Security, and Manageability of Gelified Hemostatic Matrix in Bleeding Control during Thoracic and Lumbar Spine Surgery: FloSeal versus Surgiflo. J Neurol Surg A Cent Eur Neurosurg 2016;77:139-43.

- Brundage CM, Packer RA, Jones MD. Magnetic Resonance Imaging Appearance and Mechanism of Action of Five Hemostatic Agents Used in Neurosurgery. Vet Surg 2016;45:996-1004.
- 10. Weaver FA, Hood DB, Zatina M, Messina L, Badduke B. Gelatinthrombin-based hemostatic sealant for intraoperative bleeding in vascular surgery. Ann Vasc Surg 2002;16:286-93.
- 11. Krishnan S, Conner TM, Leslie R, Stemkowski S, Shander A. Choice of hemostatic agent and hospital length of stay in cardiovascular surgery. Semin Cardiothorac Vasc Anesth 2009;13:225-30.
- Helenius I, Keskinen H, Syvanen J, Lukkarinen H, Mattila M, Valipakka J, et al. Gelatine matrix with human thrombin decreases blood loss in adolescents undergoing posterior spinal fusion for idiopathic scoliosis: a multicentre, randomised clinical trial. Bone Joint J 2016;98:395-401.
- 13. Velyvis JH. Gelatin matrix use reduces postoperative bleeding after total knee arthroplasty. Orthopedics 2015;38:118-23.
- Jo SH, Mathiasen RA, Gurushanthaiah D. Prospective, randomized, controlled trial of a hemostatic sealant in children undergoing adenotonsillectomy. Otolaryngol Head Neck Surg 2007;137:454-8.
- Dyer SR, Bathula S, Durvasula P, Madgy D, Haupert M, Dworkin J, et al. Intraoperative use of FloSeal with adenotonsillectomy to prevent adverse postoperative outcomes in pediatric patients. Otolaryngol Head Neck Surg 2013;149:312-7.
- 16. Wakelam OC, Dimitriadis PA, Stephens J. The use of FloSeal haemostatic sealant in the management of epistaxis: a prospective clinical study and literature review. Ann R Coll Surg Engl 2017;99:28-30.
- 17. Ujam A, Awad Z, Wong G, Tatla T, Farrell R. Safety trial of Floseal(R) haemostatic agent in head and neck surgery. Ann R Coll Surg Engl 2012;94:336-9.
- Oz MC, Rondinone JF, Shargill NS. FloSeal Matrix: new generation topical hemostatic sealant. J Card Surg 2003;18:486-93.
- 19. Oz MC, Cosgrove DM, 3rd, Badduke BR, Hill JD, Flannery MR, Palumbo R, et al. Controlled clinical trial of a novel hemostatic agent in cardiac surgery. The Fusion Matrix Study Group. Ann Thorac Surg 2000;69:1376-82.
- 20. Steinestel K, Geiger A, Naraghi R, Kunz U, Danz B, Kraft K, et al. Fatal thromboembolism to the left pulmonary artery by locally applied hemostatic matrix after surgical removal of spinal schwannoma: a case report. Hum Pathol 2013;44:294-8.
- 21. Administration. USFaD. Summary of Safety and Effectiveness: FloSeal1 Matrix Hemostatic Sealant; 1999.
- 22. Angioli R, Muzii L, Montera R, Damiani P, Bellati F, Plotti F, et al. Feasibility of the use of novel matrix hemostatic sealant (FloSeal) to achieve hemostasis during laparoscopic excision of endometrioma. J Minim Invasive Gynecol 2009;16:153-6.
- Somigliana E, Infantino M, Benedetti F, Arnoldi M, Calanna G, Ragni G. The presence of ovarian endometriomas is associated with a reduced responsiveness to gonadotropins. Fertil Steril 2006;86:192-6.
- 24. Biacchiardi CP, Piane LD, Camanni M, Deltetto F, Delpiano EM, Marchino GL, et al. Laparoscopic stripping of endometriomas negatively affects ovarian follicular reserve even if performed by experienced surgeons. Reprod Biomed Online 2011;23:740-6.
- Ferrero S, Venturini PL, Gillott DJ, Remorgida V, Leone Roberti Maggiore U. Hemostasis by bipolar coagulation versus suture after surgical stripping of bilateral ovarian endometriomas: a randomized controlled trial. J Minim Invasive Gynecol 2012;19:722-30.
- 26. Uncu G, Kasapoglu I, Ozerkan K, Seyhan A, Oral Yilmaztepe A, Ata B. Prospective assessment of the impact of endometriomas and their removal on ovarian reserve and determinants of the rate of decline in ovarian reserve. Hum Reprod 2013;28:2140-5.

- Urman B, Alper E, Yakin K, Oktem O, Aksoy S, Alatas C, et al. Removal of unilateral endometriomas is associated with immediate and sustained reduction in ovarian reserve. Reprod Biomed Online 2013;27:212-6.
- 28. Ata B, Uncu G. Impact of endometriomas and their removal on ovarian reserve. Curr Opin Obstet Gynecol 2015;27:235-41.
- 29. Ata B, Turkgeldi E, Seyhan A, Urman B. Effect of hemostatic method on ovarian reserve following laparoscopic endometrioma excision; comparison of suture, hemostatic sealant, and bipolar dessication. A systematic review and meta-analysis. J Minim Invasive Gynecol 2015;22:363-72.
- Sönmezer M, Taşkın S, Gemici A, Kahraman K, Özmen B, Berker B, et al. Can ovarian damage be reduced using hemostatic matrix during laparoscopic endometrioma surgery? A prospective, randomized study. Arch Gynecol Obstet 2013;287:1251-7.
- Song T, Lee SH, Kim WY. Additional benefit of hemostatic sealant in preservation of ovarian reserve during laparoscopic ovarian cystectomy: a multi-center, randomized controlled trial. Hum Reprod 2014;29:1659-65.
- 32. Raga F, Casan EM, Martinez-Aspas A, Garcia-Verdevio E, Rodriguez-Gomez C, Bonilla-Musoles F. The impact of FloSeal on ovarian reserve after laparoscopic excision of ovarian endometriomas. Molecular Human Reproduction 2009;24:103.
- 33. Ebert AD, Hollauer A, Fuhr N, Langolf O, Papadopoulos T. Laparoscopic ovarian cystectomy without bipolar coagulation or sutures using a gelantine-thrombin matrix sealant (FloSeal): first support of a promising technique. Arch Gynecol Obstet 2009;280:161-5.
- Raga F, Sanz-Cortes M, Bonilla F, Casan EM, Bonilla-Musoles F. Reducing blood loss at myomectomy with use of a gelatin-thrombin matrix hemostatic sealant. Fertil Steril 2009;92:356-60.
- Han LY, Schimp V, Oh JC, Ramirez PT. A gelatin matrix-thrombin tissue sealant (FloSeal) application in the management of groin breakdown after inguinal lymphadenectomy for vulvar cancer. Int J Gynecol Cancer 2004;14:621-4.
- 36. Köhler C, Kyeyamwa S, Marnitz S, Tsunoda A, Vercelino F, Schneider A, et al. Prevention of lymphoceles using FloSeal and CoSeal after laparoscopic lymphadenectomy in patients with gynecologic malignancies. J Minim Invasive Gynecol 2015;22:451-5.
- Clapp M, Huang JC. Use of FloSeal Sealant in the Surgical Management of Tubal Ectopic Pregnancy. Case Rep Obstet Gynecol 2013;2013:906825.
- Watrowski R. Hemostatic gelatine-thrombin matrix (Floseal(R)) facilitates hemostasis and organ preservation in laparoscopic treatment of tubal pregnancy. Arch Gynecol Obstet 2014;290:411-5.
- Gorry A, Morelli ML, Olowu O, Shahid A, Odejinmi F. Laparoscopic management of abdominal ectopic pregnancy using FLOSEAL Hemostatic Matrix. Int J Gynaecol Obstet 2012;117:83-4.
- Watrowski R, Lange A, Möckel J. Primary omental pregnancy with secondary implantation into posterior cul-de-sac: laparoscopic treatment using hemostatic matrix. J Minim Invasive Gynecol 2015;22:501-3.
- 41. Moatti Z, Gorry A, Odejinmi F. Use of haemostatic matrix to arrest a massive obstetric haemorrhage from a posterior vaginal wall haematoma. Eur J Obstet Gynecol Reprod Biol 2014;181:342-3.
- Moriarty KT, Premila S, Bulmer PJ. Use of FloSeal haemostatic gel in massive obstetric haemorrhage: a case report. BJOG 2008;115:793-5.
- 43. Lemmer R, Albrech M, Bauer G. Use of FloSeal hemostatic matrix in a patient with severe postpartum hemorrhage. J Obstet Gynaecol Res 2012;38:435-7.

- 44. Whiteside JL, Asif RB, Novello RJ. Fibrin sealant for management of complicated obstetric lacerations. Obstet Gynecol 2010;115:403-4.
- 45. Nandi A, Wallace S, Moore J. Use of FloSeal to stop persistent intraoperative bleeding during caesarean section. J Obstet Gynaecol 2012;32:34-5.
- 46. Wohlmuth CT, Dela Merced J. Gelatin-thrombin hemostatic matrix in the management of placental site postpartum hemorrhage: a case report. J Reprod Med 2011;56:271-3.
- Law LW, Chor CM, Leung TY. Use of hemostatic gel in postpartum hemorrhage due to placenta previa. Obstet Gynecol 2010;116(Suppl 2):528-30.
- 48. Ferschl MB, Rollins MD. Thromboemboli, acute right heart failure and disseminated intravascular coagulation after intraoperative application of a topical hemostatic matrix. Anesth Analg

2009;108:434-6.

- 49. Clapp B, Santillan A. Small bowel obstruction after FloSeal use. JSLS 2011;15:361-4.
- 50. Thomas PJ, Tawfic SN. Eosinophil-rich inflammatory response to FloSeal hemostatic matrix presenting as postoperative pelvic pain. Am J Obstet Gynecol 2009;200:10-1.
- Hobday CD, Milam MR, Milam RA, Euscher E, Brown J. Postoperative small bowel obstruction associated with use of hemostatic agents. J Minim Invasive Gynecol 2009;16:224-6.
- 52. Suzuki Y, Vellinga TT, Istre O, Einarsson JI. Small bowel obstruction associated with use of a gelatin-thrombin matrix sealant (FloSeal) after laparoscopic gynecologic surgery. J Minim Invasive Gynecol 2010;17:641-5.